Date: 22.10.2022; 1401/07/30

Patient's Name: M.B

Responsible Physician: Dr.Alipour

Patient presentation: A 34 year-old woman with positive family history of her grandmother. Sonography: Mass, left breast, 8mm, 3 o'clock, B4a. PH/E: Normal Pathology: Sonography guided CNB was myoepitheliosis. MRI: B2

Question:

What is the treatment plan?

Recommended plan:

1-Mammography 2-Wire excisional biopsy

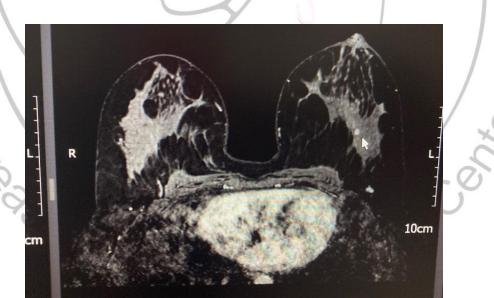

Breast MRI, The arrowhead shows the mass.