

**Date:** 15.10.2022; 1401/07/23

**Patient's Name:** S.Y

**Responsible Physician:** Dr.Miri

**Patient presentation:** A 52 year-old woman, with increase in the size of right breast mass.

**US and MRI:** Vascular lesion 88 \* 102\* 77 mm in right pectoral: arteriovenous malformation

**In PH/E:** Pulsatile mass in pectoral muscle

**Question:**

What is the treatment plan?

**Recommended plan:**

- 1- Angioembolization
- 2- Surgery

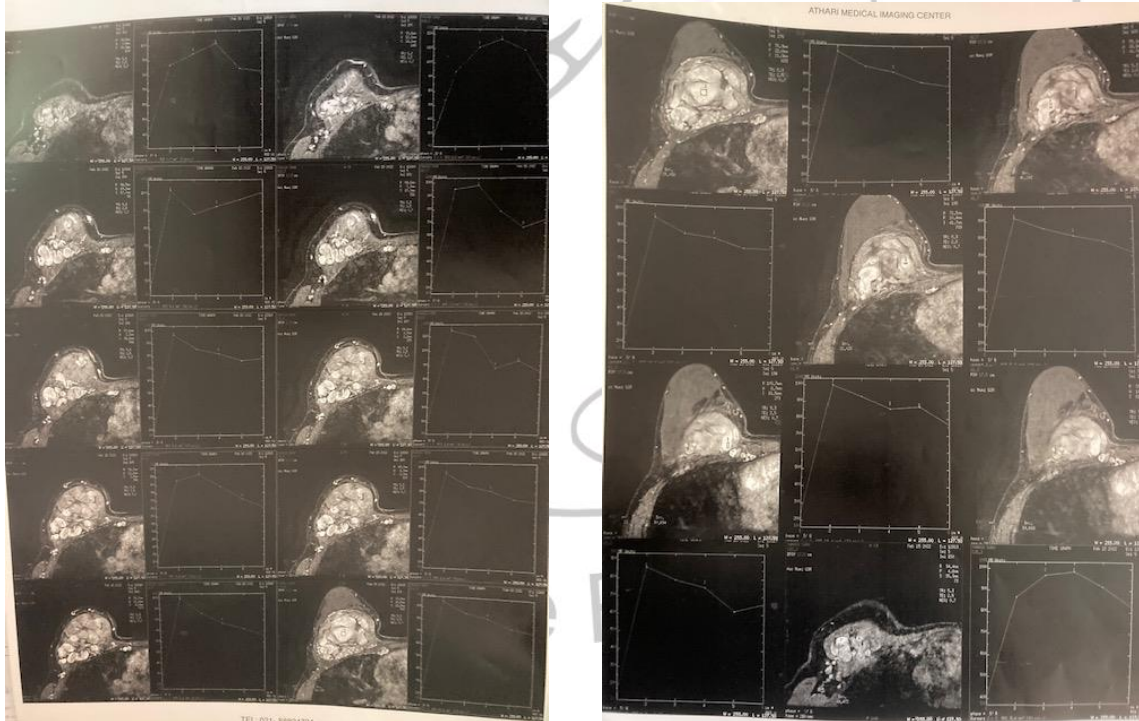

**Breast MRI**