

Date: 28.01.2023; 1401/11/8

Patient's Name: H.O

Responsible Physician: Dr.Tooge

Patient presentation: A 54 year-old woman with history of right breast cancer from 4 years ago (1397) that underwent right Modified Radical Mastectomy (MRM), (IDC, ER: positive, HER-2: negative), adjuvant chemotherapy and radiotherapy. After 14 months (1399) skin metastases on mastectomy bed appeared that after excisional biopsy, metastasis was proven. Aromasin and Palbocap started for her. Now she is referred with skin recurrence, again PET scan was done and increased uptake was seen in the skin metastases only.

Question:

What is the treatment plan?

Recommended plan:

- 1-Wide local excision
- 2-Change in endocrine line



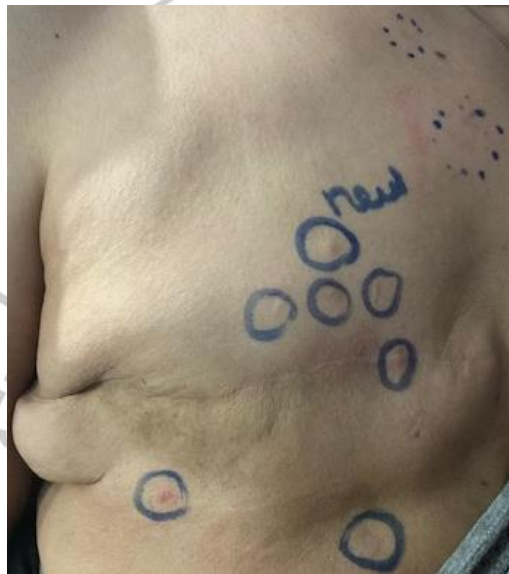

Figure 1: Skin metastases