

**Date:** 31.12.2022; 1401/10/10

**Patient's Name:** Z.A

**Responsible Physician:** Dr.Mohagheghi

**Patient presentation:** A 42 year-old woman, with multiple cyst in left breast, due to increase in the size, needle aspiration was done, its FNA result was positive for malignancy, she was referred to CNB, that it was not possible.

**MRI:** Non mass enhancement, without mass.

**Question:**

What is the treatment plan?

**Recommended plan:**

1-Target US

2-Review of cytology

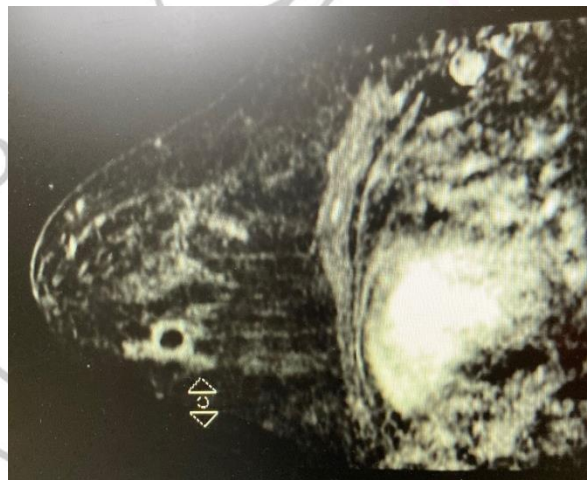

**Figure 1: MRI of breast, Cyst and NME**