

Date: 12.10.2024; 1403/07/21

Patient's Name: A.V

Responsible Physician: Dr. Esphandbod

Patient presentation: A 38-year-old woman presented with left locally advanced breast cancer and lymphadenopathy

CNB: IDC, ER: positive, PR: positive, HER-2: negative.

She was candidate for neoadjuvant chemotherapy.

PET-CT Scan: Liver metastasis.

Liver MRI: No metastases.

Question:

Is liver mass metastatic or not?

Recommended plan:

- Liver metastasis, Neoadjuvant chemotherapy then breast surgery and metastasectomy.

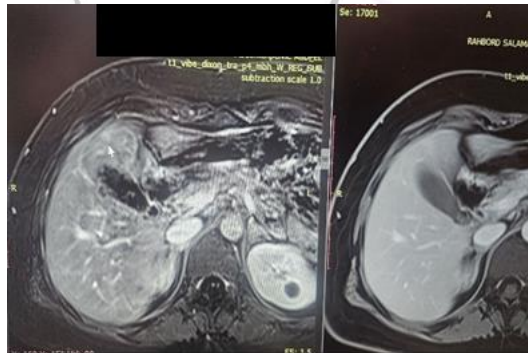

Figure 1: Liver MRI doesn't show any metastasis.

Breast Disease Research Center