

**Date:** 07.29.2022; 1401/05/08

**Patient's Name:** S.R

**Responsible Physician:** Dr.Motamedi

**Patient presentation:** A 37 year-old woman known case of right breast cancer that BCS and chemoradiotherapy were done for her

**Pelvic MRI:** right ovarian cystic mass (5 cm)

**Question:**

What is the next plan?

**Recommended plan:**

Repeat of pelvic MRI is recommended.

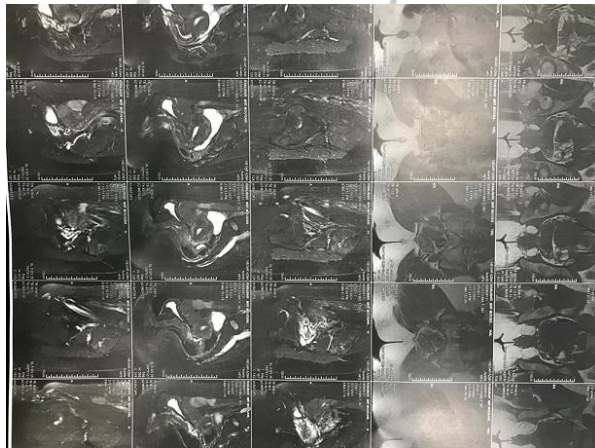

Breast Disease Research Center