

Date: 06.18.2022; 1401/03/28

Patient's Name: F.Gh

Responsible Physician: Dr.Mohammadi

Patient presentation: Known case of right breast cancer (inflammatory) that 7 years ago NAC and MRM were done for her

Pathology: IDC, ER: -, PR: -, HER-2: 3+

She presented with recurrence 3 months after her surgery

After 1 year she presented with recurrence in her chest wall skin and left breast involvement that NAC and left mastectomy were done for her

After her surgery radiotherapy was done

Staging: normal

Question:

What is the treatment plan?

Recommended plan:

Surgery was not recommended.



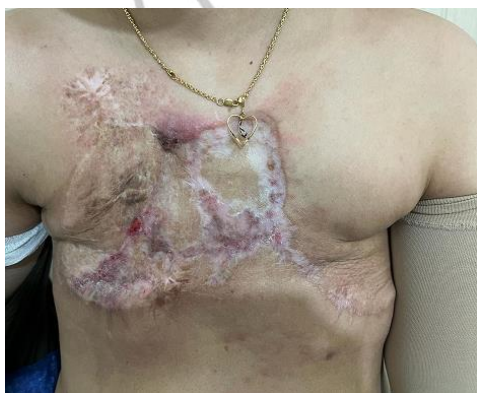

دانشگاه علوم پزشکی تهران
مرکز تحقیقات بیماری‌ها
Disease Research Center