

Date: 30.10.2021; 1400.08.08

Patient's Name: L.SH

Responsible Physician: Dr.Omranipour

Patient presentation: A 50 year-old lady with axillary skin lesion since 2 years ago now become ulcerated, incisional biopsy: derm involved by MBC, luminal A
Mamo, US, MRI, CT, bone scan are Normal

Question:

What's the next plan?

Recommendation:

Surgical excision



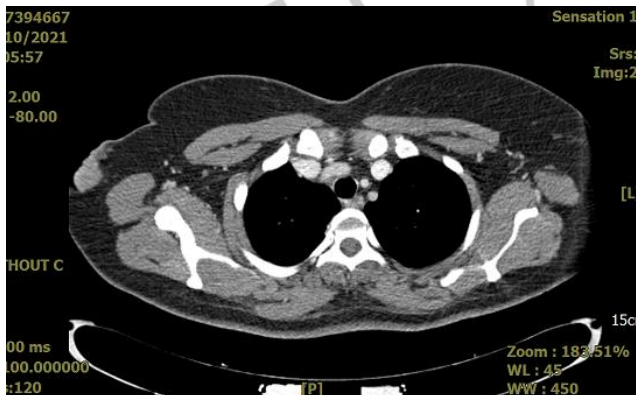

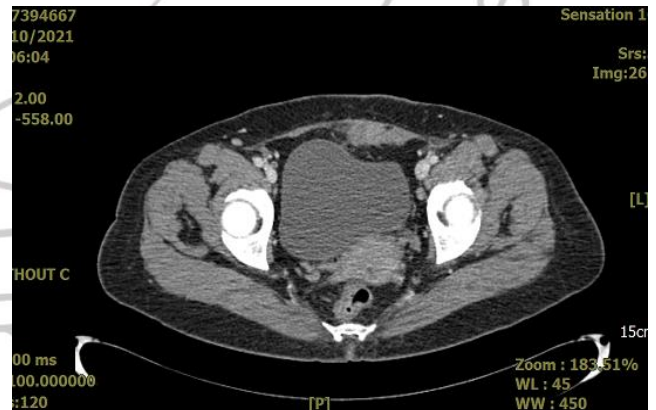

مرکز تحقیقات بیماریهای پستان

