Date: 19.06.2021; 1400.03.29

Patient's Name: M.Sh

Responsible Physician: Dr.Omranipour

(1 1 1 Patient presentation: A 20 year old-pregnant woman with left breast erythema who underwent US guided CNBx Because of no response to Anti biotic therapy, then open skin bx for inflammatory breast cancer assessment.

. 1

PEx: skin erythema in periareolar(about 30% of breast skin) US: Two mass in left UOQ, midzone, 3 o'clock (11mm & 12mm) & negative axillary LN CNB: IDC, G1, ER+, PR+, HER2 -, Ki67 15-20%, Skin Bx: negative

Question:

NAC plus BCS or mastectomy?

Recommendation:

1.NAC then mastectomy (inflammatory breast cancer).

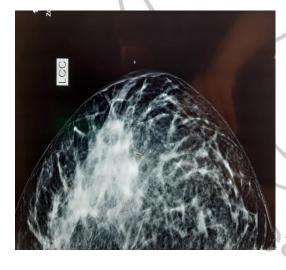

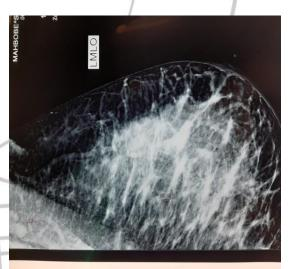

U



