

**Date:** 01.05.2021;1400.02.11

**Patient's Name:** M.Kh

**Responsible Physician:** Dr.Aghili

**Patient presentation:** A 65 year-old woman with right Breast Cancer (8cm mass in Right UIQ) and olig -bone-metastasis who referred for NAC

FH: negative

PhEx: A 8cm mass in right UIQ without any LAP

US: Right axillary suspicious LAP

CNB: IDC, G2, ER+(95%), PR+(5%), HER2-(1+), Ki67 10-12%

LN Bx: negative

Bone Scan: multiple bone metastases (parietal bone, sternum, iliac)

**Question:**

What's the next plan?

Is she a candidate for NIMAD trial?

**Recommendation:**

1. Whole Spine MRI.

2. Chemotherapy with curative intention.

Breast Disease Research Center

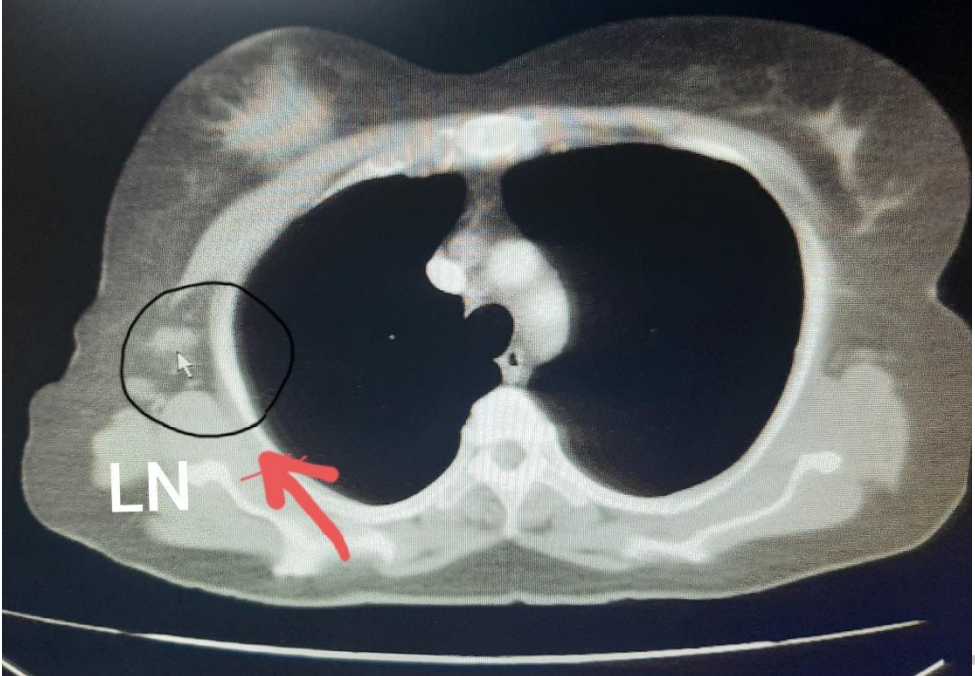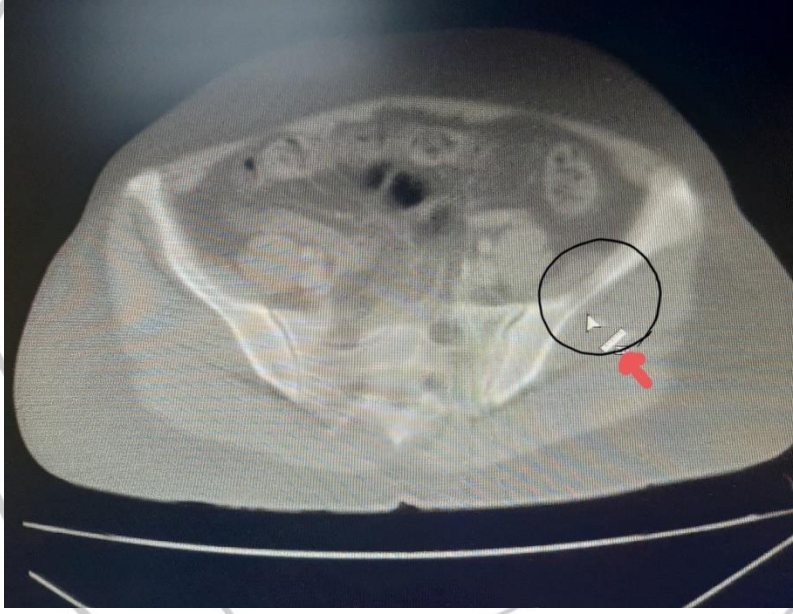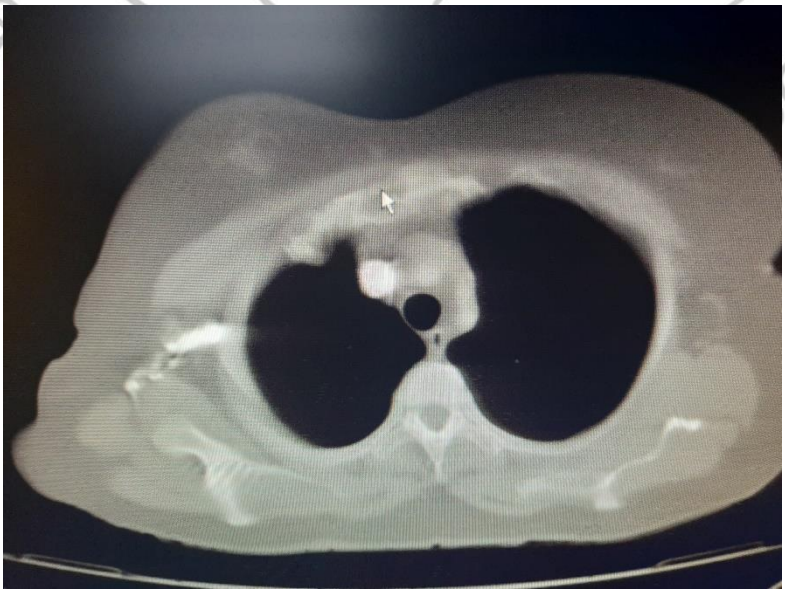

کتان  
56  
Breast  
n Center