Date: 10.4.2021;1400.1.21

Patient's Name: M.A

Responsible Physician: Dr. Elahi

Patient presentation: A 42 year- old woman with right breast cancer and

By Disease Research Cerit

suspicious liver mass and T5-6 lesions.

FH: negative

MG & US: Right UOQ mass

CNBx: ILC, G2, ER+,PR+, HER2 -,

Bone Scan: T5 is suspicious

CT: 44mm liver mass

MRI: T5-6 lesions and liver single mass (in favor of metastases),

Question: What's the next plan?

Considered plan:

1.Breast MRI

2 .Local treatment of primary site (nimad trial)

3 .Bone lesion Bx (OR PET scan)

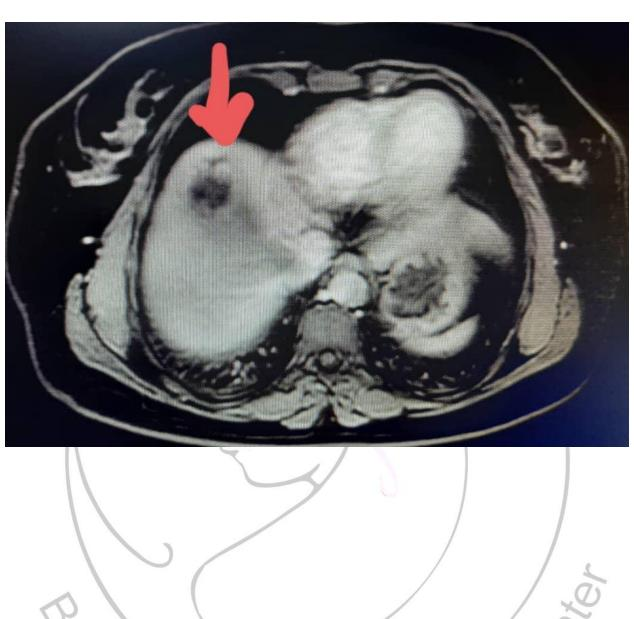

Dr. Disease Research Cerio