Date: 13 July 2019. 98/4/22.

Patient's Name: A.A.

## Responsible Physician: Dr. Miri.

## **Patient Presentation:**

-A 51 year old female with breast cancer (IDC on CNB) underwent MST+SLNB with negative sentinel LN on frozen section analysis.

-Permanent pathology examination reported: DCIS (no residual IDC), SLN: micromestastasis, NSLN: involved.

Question: What should be done for axilla treatment: completion surgery or just RT?

Recommended Plan: IHC and axillary US should be done to decide about treatment of the axilla.

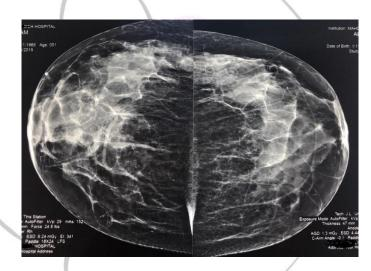

Mammogram of the patient which shows right periareolar skin thickening.

as Disease Research C

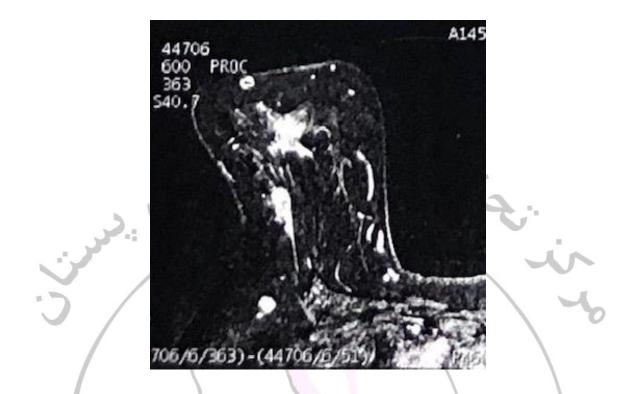

Breast MRI of the patient which shows right suspicious breast lesion and suspicious axillary LN.

