

Date: 8 Feb 2019. 98/11/19.

Patient's Name: Gh. Sh.

Responsible Physician: Dr. Omranipour

Patient Presentation:

- A38 year old female with history of mammoplasty 5years ago, with right breast cancer
- Surgery: BCS+ SLNB
- Pathology: Invasive ductal carcinoma, grade III, positive lympho-vascular invasion
- Immunohistochemistry: ER+ 10%, PR-, HER2-, Ki67 3

Question: Does she need chemotherapy?

Recommended Plan: chemotherapy, radiotherapy, hormone therapy



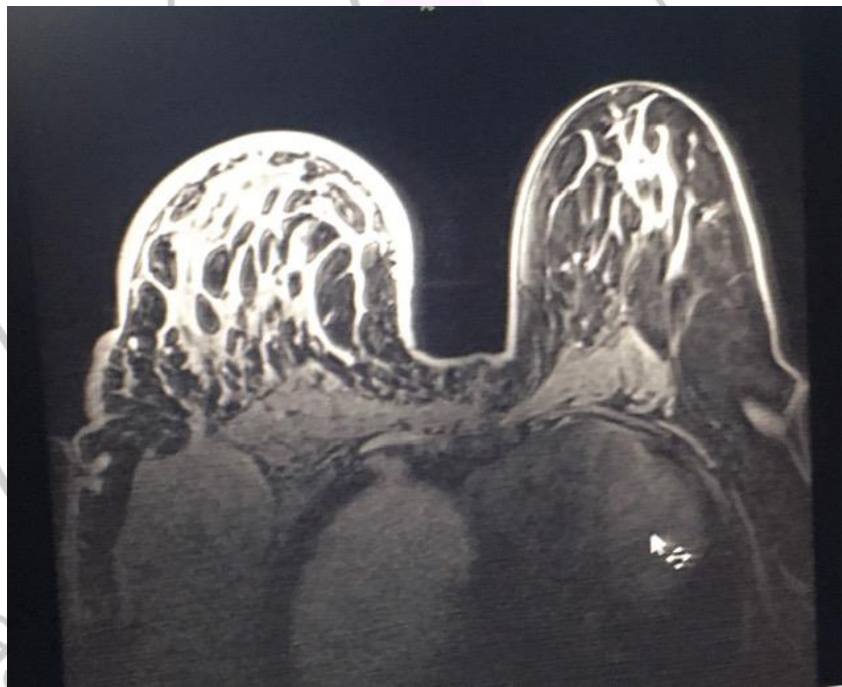

MRI of Huge axillary mass in a patient known case of Merkel cell carcinoma