

Date: 18 Jan 2019. 98/10/28.

Patient's Name: M. H.

Responsible Physician: Dr. Alipour

Patient Presentation:

- A 48year old female, right locally advanced breast cancer
- Sonography: mass 130*103*62cm, involved axillary lymph node
- Breast core needle biopsy: mucinous carcinoma, grade I
- Immunohistochemistry: ER+, PR-, Her2-, Ki67 5-8%
- Bone scan: suspicious for metastasis in S1
- Abdominopelvic CT scan: normal
- CXR: normal

Question: what is the next plan?

Recommended Plan: biopsy of S1, neo-adjuvant chemotherapy and evaluation of response; surgery if no response



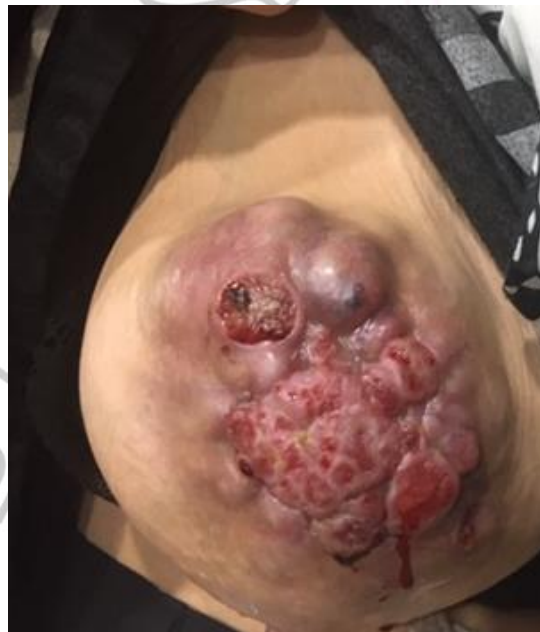

Mucinous carcinoma of breast