

Date: 2019/03/09

Patient's Name: Z.GH

Responsible Physician: Dr. Shahi

Patient presentation:

- 44years – positive family history (her mother)
- History of left breast mass , Ultrasound : BIRADS4c. Underwent core needle biopsy
- Pathology: DCIS
- Underwent mastectomy and sentinel lymph node biopsy . 7/7 Lymph nodes were free
- There is a suspicious site in her bone scan on T1 vertebra which is not malignant based on MRI.
- **Question:** Plan?

Recommended tests: no further test needed

Considered plan: Endocrine therapy

IMS

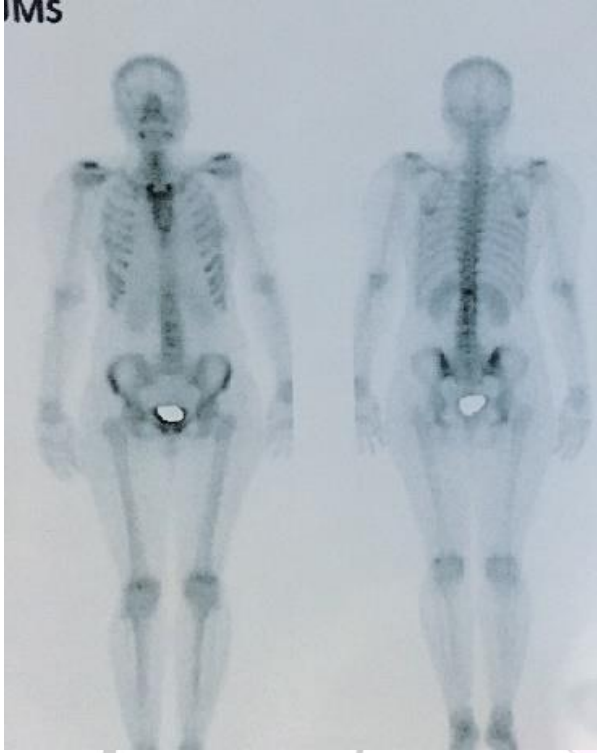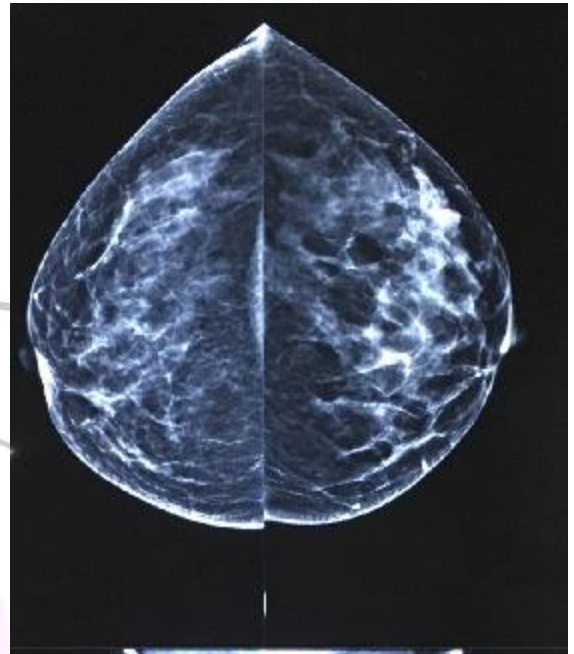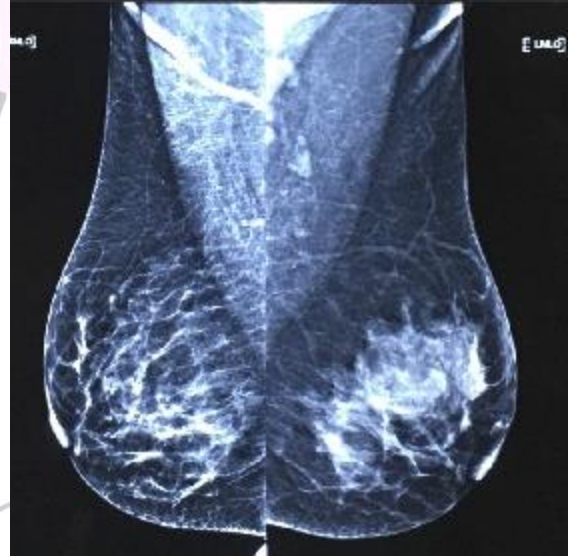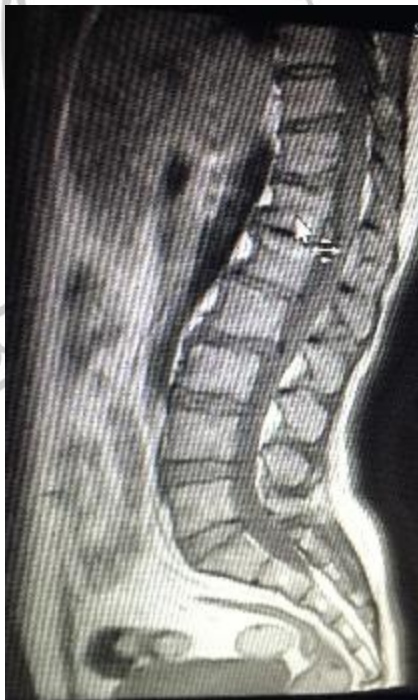

se Research C