

**Date:** 2019/03/09

**Patient's Name:** M.K

**Responsible Physician:** Dr. Kheradmand

**Patient presentation:**

- 16years – negative family history
- Left breast mass and ulcer. Underwent excision
- Pathology: malignant phyllodes tumor
- She experienced re-excision which was compatible with high grade sarcoma
- She has a left pulmonary nodule
- **Question:** Plan?

**Recommended tests:** Lung lesion core needle biopsy, PET scan

**Considered plan:** neo-adjuvant chemotherapy

مركز تحقیقات بیماریهای پستان  
Breast Disease Research Center



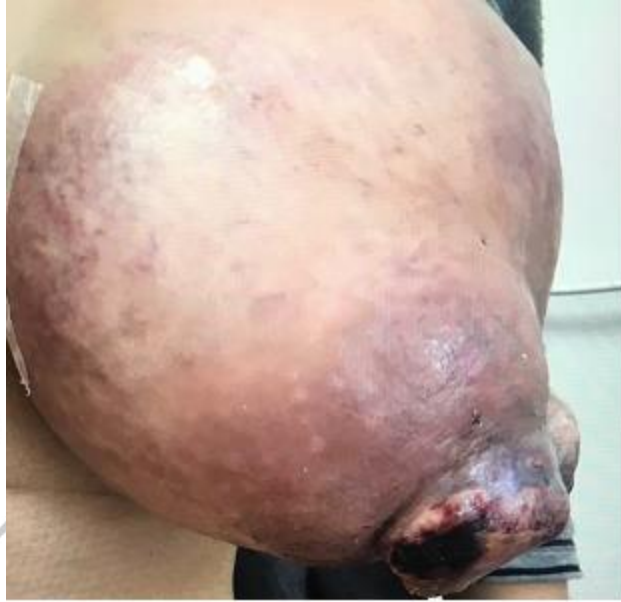

پستان

مدیر تحقیق

