

Date: 2019/02/23

Patient's Name: S.GH

Responsible Physician: Dr. Mashayekhi

Patient presentation:

- 34years – positive family history (her mother)
- History of left breast cancer 2015 underwent breast conservation and axillar dissection. Pathology: invasive ductal carcinoma , 13/13 negative lymph nodes. Received chemotherapy and radiotherapy.
- She experienced regional recurrence (2016)in supraclavicular area treated with surgery and re-irradiation .
- she had positive right axillary lymph node and left breast recurrence which was treated with right left mastectomy , right mastectomy and axillary dissection followed by chemotherapy. (2017)
- Now she has left chest wall mass and pulmonary nodules
- **Question:** Plan?

Recommended tests: no further test needed

Considered plan: chemotherapy should be continued



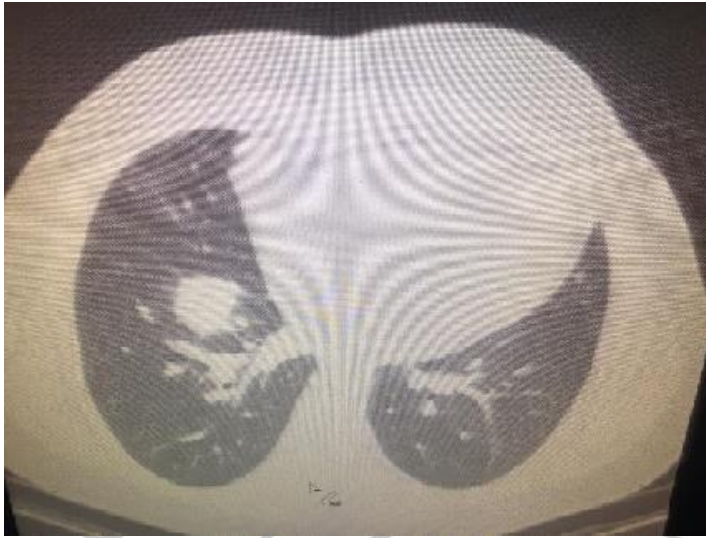

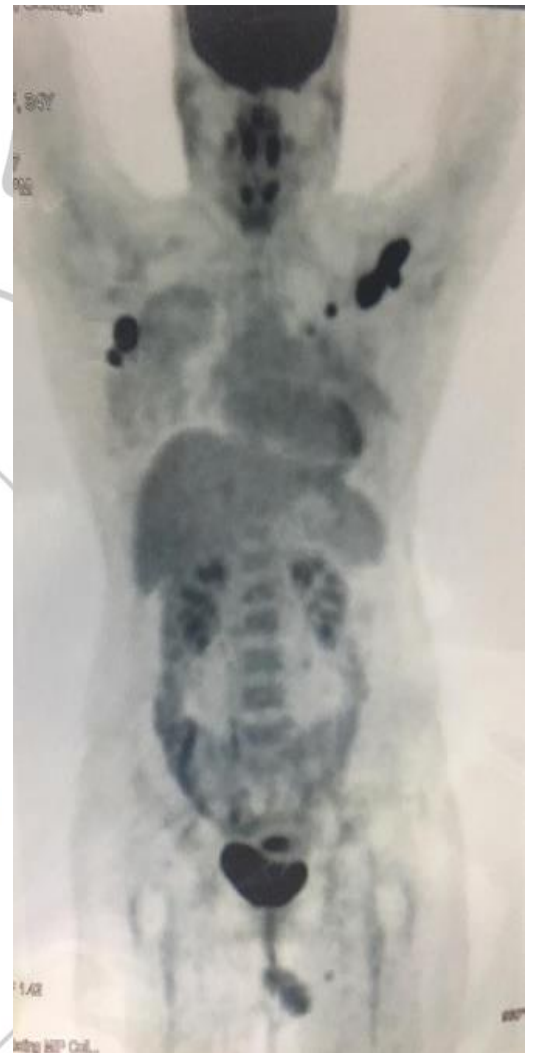

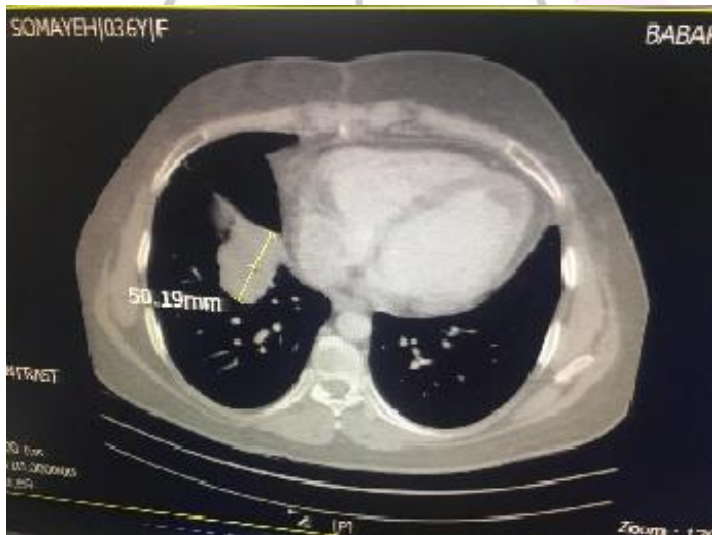

Breast Disease Research Center