

Date: 2019/01/12

Patient's Name: S.H

Responsible Physician: Dr.Miri

Patient presentation:

- 47yrs- FH-
- History of augmentation mammoplasty with implant 8 years ago
- Mass in right breast on screening breast MRI
- Underwent core biopsy, pathology: compatible with invasive ductal carcinoma, ER+ PR+ HER2 - Ki67:25%.
- Breast conserving surgery and axillary lymph node dissection
- Pathology: 12 mm mass representing invasive lobular carcinoma, 9/9 lymph nodes free, one margin involved by lobular carcinoma in situ (LCIS)

Question: plan?

Recommended tests: no further test needed

Recommended plan: Radiotherapy and Hormone therapy

پستان

مرکز



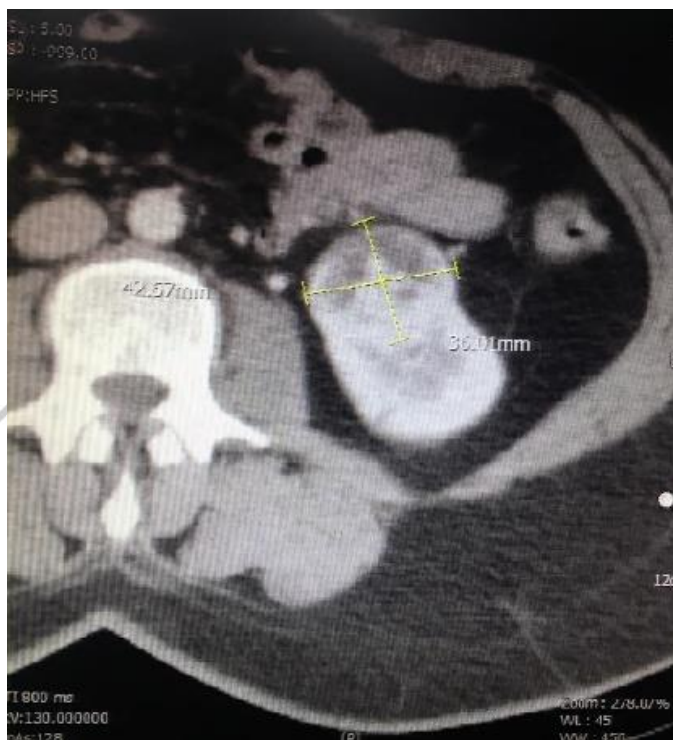

Breast Dis

Research Center

